



Paleodontology: The relatively unexplored aspect of Forensic Odontology.

¹Sanpreet Singh Sachdev, ²Tabita Joy Chettiankandy, ³Manisha Ahire Sardar,
⁴Sonali Kadam, ⁵Vivek Pakhmode

^{1,2,3,5}Department of Oral Pathology and Microbiology Institute: Government Dental College and Hospital, Mumbai

⁴Department of Oral Medicine and Radiology Institute: Government Dental College and Hospital, Mumbai

Abstract:

The scope of Forensic Odontology is not only limited to medicolegal cases related to present-day humans but also extends to involve study of archaeological remains. Paleodontology is a subset field of Forensic Odontology that deals exclusively with such specimens with an objective to provide insights about oral as well as general aspects of ancient populations. The goal of such research would be to gain knowledge about our ancestral populations and subsequently, our own history along with phylogenetic correlation. The present review provides information about research conducted in various aspects of the field of Paleodontology while simultaneously elaborating its scope.

Keywords: Archeology; Dentition; Fossils; Dental Modifications

Introduction:

Paleodontology can be defined as the study of teeth and associated oral structures through skeletal or fossil remains. [1] Etymology of the term has been derived from Greek words: “palaios” – ancient, “odontos” – tooth, and logos - study. The concept has gained interest of some researchers since the presentation of findings 'paleostomatological' research at an annual meeting of speleologists of Bosnia in 2004. [2] The essence of Paleodontology lies in study of teeth since they provide valuable information about the departed such as regional/community dental characteristics, individual variations, cultural practices, contamination exposures, migratory changes, pathological findings, oral hygiene habits. [3] Additionally, teeth being the strongest structures of the human body, are highly resistant to deterioration by the environmental physical, chemical, thermal, taphonomic or biological factors. [4] Individual and class dental traits further provide insights about genetic and environmental influences on teeth of ancient populations.

The observations and methodology of Paleodontology

broadly overlap with the discipline of Forensic Odontology except for the fact that the latter is most commonly concerned with legal cases rather than phylogenetic research. In other words, Paleodontology utilizes the modalities of Forensic Odontology in order to present results under archaeological circumstances. [1] Apart from dentists, molecular biologists have also developed interest for research in this abstruse field, consequently generating opportunities for collaborative multidisciplinary research. [5] The subsequent text further elaborates various aspects of Paleodontology in scientific research and bioarcheology.

Address for Correspondence : Dr. Sanpreet Singh Sachdev
Department of Oral Pathology and Microbiology,
Government Dental College and Hospital,
P.D. Mello Road, Fort, Mumbai
Email: sunpreetss@yahoo.in

Received : 13-10-2020

Accepted : 16-03-2021

Published: 30-06-2021

Access this article online	
Website: www.ipafo.org	Quick Response Code 

DOI: 10.53275/inapfo.2231-1092-2231-15721013	

How to cite this article: Sachdev SS, Chettiankandy TJ, Sardar MA, Kadam S, Pakhmode V. Paleodontology: The relatively unexplored aspect of Forensic Odontology. J Indo Pacific Academy Forensic Odontology 2021;10(1): 15-18.

Various aspects of Paleodontology:

Dental Traits and Environmental Influences:

Observation of general metric and non-metric, individual and class dental traits amongst archaeological remains of ancient populations provide an insight with respect to their prevalence and geographical variations. Metric analysis of teeth can be linked to general trends of growth in a population [6]. Additionally, certain non-metric traits can be frequently noted within populations in different geographical areas. An example of such a trait would be presence of 'Shovel-shaped incisors' which is a hereditary dental trait commonly noted in populations of Asian or Native American origin. [7] Additionally, significant prevalence degree of hypoplasia or fluorosis could aid in identification of genetic and environmental influences on dentition of ancient populations. [8] Other definitive non-metric traits include Cusp of Carabelli, wrinkled molars, cusp seven, accessory ridges in canines, to name a few. [9,10]

Behavioral and Cultural practices:

One of the chief implications of Paleodontology is correlation of dental modifications with behavioral and cultural practices of an ancient population [11]. Dental modification can be described as intentional or unintentional modification of teeth caused by pathologies, traumatic or cultural factors [12]. Teeth get modified for various purposes other than wear from mastication and attrition such as regularly holding objects between them, decoration or intentional modifications for aesthetic or cultural purposes. [13] Some examples of such practices include: V-shaped mutilation of maxillary incisors in ancient Turkish population, [14] filing of teeth with modification exhibiting 'T' pattern in males and 'diamond' pattern in females in adults of Indonesian royal families. [15,16] These modifications could have a ritualistic value for the population, for example, deeming an individual of a suitable age for marriage or hunting. Likewise, in animal dentitions, long and sharp canines have been associated with aggressive social behavior and competition amongst males. [17] This is demonstrable in ancient male primates, camels and wild boars exhibiting sharp and prominent cuspids. [18] [Figure 1]



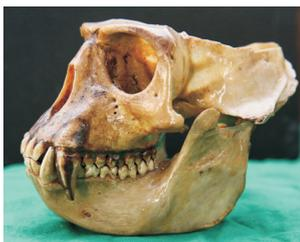

Figure 1: Prominent, long cuspids in a Male Primate specimen

suggestive of aggressive social behavior and male-to-male competition. [Courtesy: Museum specimen, Department of Oral Pathology, Government Dental College and Hospital, Mumbai].

Oral Hygiene Status:

The number of teeth with carious involvement, alveolar bone levels, missing teeth, fenestrations, dehiscence and other related findings elucidate oral health status of the ancient populations in general. [6] Attrition of occlusal surface is usually evident in teeth recovered from archaeological sites, the severity of which is greater than modern-day dentitions owing to advent of processed foods. [19,20] Presence of sharp cusp tips and incisors in older primates provides further evidence pertaining to their coarse and raw carnivorous diet. [Figure 2] The relatively coarse and raw diet of ancient populations also ensured regular and sufficient cleansing of surfaces of teeth, subsequently, allowing minimal chance for long-term calculus deposition. [21] Thus, alveolar bone loss resulting from periodontal diseases could be correlated as a part of evolutionary process. [22]



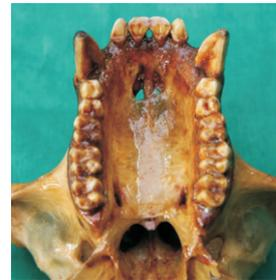

Figure 2: Sharp and pointed incisor teeth in older Primates indicative of raw and coarse carnivorous diet. [Courtesy: Museum specimen, Department of Oral Pathology, Government Dental College and Hospital, Mumbai]

Gender Determination:

Sexual dimorphism in humans has been attributed to the different growth trajectories of males and females. The condyle and ramus components of the mandible are considered to exhibit greatest morphological differences based on gender. [23] Previous research has led to significant findings when distinguishing sexes of archaeological specimens based on intra-ramus and inter-ramus dimensions. [24] Distinct dental modifications for separate sexes carried out as a part of cultural practices further aid in sex determination. [16] Both the metric as well as non-metric

dental traits can be effectively utilized for aiding in gender determination amongst archaeological specimens. Apart from dental features, the entities that can be correlated with gender extend to include other bones of the skull, particularly the frontal bone.

Age Estimation:

Dental age estimation has always been an integral part of cases pertaining to forensic odontology. Teeth are particularly suitable for dental age estimation since they exhibit numerous age-related changes such as fatty degeneration, pulpal atrophy, calcifications, pigment deposits, reduction in size of pulpal cavity, increased cementum thickness, attrition and change in optical properties of the tooth structure. [25] Determining exact chronological age can be extremely challenging and various modalities have been employed for the same. These include assessment of suture closures, teeth erupted and shed, amount of attrition and numerous other entities. [1] The technique that offers the highest probability of accurate age estimation can be rightly deemed as superior and valid in the court of law.

However, many of these methods involve procurement of teeth from the specimens, which is mostly contraindicated in paleontological specimens. [26] Non-invasive methods that do not disturb the integrity of the specimens should be considered in such cases. Over the years, various techniques for age estimation by dental specimens or tissues have been developed, of which the mostly commonly employed are radiographic methods. [27] Radiographic methods are particularly suitable for paleontological studies because of their inherent non-destructive nature, feasibility, efficiency and reasonably high degree of accuracy in estimation of age.

Recent Advances:

The advent of DNA extraction and amplification techniques have definitely revolutionized the field of Forensic Odontology as a whole and these can be effectively utilized in Paleontology. [28] These modalities could provide valuable information about the genetic makeup of ancient population which would have otherwise been considered as impossible a few decades ago. Modern-day digital impression techniques by means of laser scanners combined with subsequent 3D printing are able to provide precise replication

of the archaeological specimens. [29] Overall, the improved techniques for visualization and reconstruction of archaeological evidence would definitely enhance the quality of paleontological research. [30]

Conclusion :

Although abstruse at present, the field Paleontology offers numerous areas for research within its wide field of scope. Majority of research pertaining to the subject has been carried out in the European continent. In a diverse country with rich cultural heritage such as India, there is yet much to be explored that would provide valuable insights into the ancient populations. Recent advances in technology and renewed interest of experts from other fields would also encourage improved collaborative research projects in the field of Paleontology.

References:

1. Kova evi A, Gruengold L. Are there any similarities and/or differences in sex determination methods used in forensic dentistry and paleontology?. *Bulletin of the International Association for Paleontology*. 2010;4(1):33-5.
2. Zukanovic A. Beginning of paleostomatological research in BH. *Communication at Annual meeting of speleologists of Bosnia and Herzegovina, Zavidovici, Bosnia and Herzegovina, 2004.*
3. Hillson S. Recording dental caries in archaeological human remains. *International Journal of Osteoarchaeology*. 2001;11(4):249-89.
4. Schotsmans EM, Márquez-Grant N, Forbes SL. *Taphonomy of human remains*. Somerset: John Wiley & Sons, Incorporated; 2017. Available from https://books.google.com/books/about/Taphonomy_of_Human_Remains.html?id=0fn7DQAAQBAJ [Last accessed 18th January, 2021]
5. Zukanovi A. Paleontology in Bosnia and Herzegovina—History and Perspectives. *Bulletin of the International Association for Paleontology*. 2007 Dec 16;1(2):10-2.
6. Zinoviev AV. Review of human bone remains from Smolensk necropolis (19th century, Tver, Russia): excavations of 2018. *Bulletin of the International Association for Paleontology*. 2018 Dec 30;12(2):54-8.

7. Portin P. And Alvesalo L. The inheritance of shovel shape in maxillary central incisors. *Am J Phys Anthropol.* 1974; 41:59-62.
8. Boldsen JL. Early childhood stress and adult age mortality-A study of dental enamel hypoplasia in the medieval Danish village of Tirup. *Am J Phys Anthropol.* 2007;132(1):59-66.
9. Turner C, Nichol C, Scott G. Scoring procedures for key morphological traits of the permanent dentition: The Arizona State University dental anthropology system. In: Kelly M, Larsen C, editors. *Advances in Dental Anthropology.* New York: Wiley-Liss; 1991. p. 13-31.
10. Alt KW, Rosing FW, Teschler-Nicola M. *Advances in Dental Anthropology: fundamentals, limits, and prospects.* Wien; New York: Springer; 1998.
11. Mata AC. *Dental treatments in pre-hispanic Mesoamerica.* San Francisco: The Pre-Columbian Art Research Institute, 1994; Vol. 9.
12. Roberts CA. and Manchester K. *The archaeology of disease.* Gloucestershire: Sutton Publishing; 2005.
13. Romero J. Dental mutilation, trephination, and cranial deformation. In: Wauchope R, Stewart TD, editors. *Handbook of Middle American Indians.* Austin: University of Texas Press, 1970; 50-67
14. Afsin H, Cagdir AS, Büyük Y, Karaday B. Cosmetic dentistry in ancient times: V-shaped dental mutilation in skeletal remains from Corycus, Turkey. *Bulletin of the International Association for Paleodontology.* 2013 Dec 23;7(2):148-56.
15. Prayudi A, Suriyanto RA, Rahmawati NT. Teeth of Royalty from a burial in Jera Lombo'E, South Sulawesi, Indonesia. *Bulletin of the International Association for Paleodontology.* 2018 Jun 21;12(1):23-8.
16. Koesbardiati T. Social identity: an interpretation of dental modification practices on Indonesian historical human remains. *Bulletin of the International Association for Paleodontology.* 2016 Dec 29;10(2):60-5.
17. Irish JD, Nelson GC, editors. *Technique and Application in Dental Anthropology.* Cambridge: Cambridge University Press; 2008.
18. Sachdev SS, D'Souza ZI, Chettiankandy TJ, Sardar MA, Pakhmode V, D'Souza T. Characteristic features and terminologies of mammalian dentition – A conspectus. *Int J Forensic Odontol* 2020;5:23-9. DOI: 10.4103/ijfo.ijfo_9_20
19. Ortner DJ. *Identification of pathological conditions in human skeletal remains.* San Diego: Academic Press; 2016
20. Eshed V, Gopher A, Hershkovitz I. Tooth wear and dental pathology at the advent of agriculture: new evidence from the Levant. *Am J Phys Anthropol.* 2006;130(2):145-159.
21. Lieverse AR, Link DW, Bazaliiskiy VI, Goriunova OI, Weber AW. Dental health indicators of hunter-gatherer adaptation and cultural change in Siberia's Cis-Baikal. *Am J Phys Anthropol.* 2007;134(3):323-339.
22. Mitsis FJ, Taramidis G. Alveolar bone loss on neolithic man remains on 38 skulls of Khirokitia's (Cyprus) inhabitants. *J Clin Periodontol.* 1995; 22: 788-93.
23. Humphrey LT, Dean MC, Stringer CB. Morphological variation in great ape and modern human mandibles. *J. Anat.* 1999; 195:451-513.
24. Vodanovic M, Dumancic J, Demo Z, Mihelic D. Determination of sex by discriminant function analysis of mandibles from two Croatian archeological sites. *Acta Somatica Croat* 2006;40:263-77
25. Wedl C. *The pathology of the teeth with special reference their anatomy and physiology.* Philadelphia: Linsay & Blakiston; 1872.
26. Šebe i V, Hoch A, Sabali M. How to estimate dental age in paleodontology?. *Bulletin of the International Association for Paleodontology.* 2010 Jun 28;4(1):27-32.
27. Kvaal S, Solheim T. A non-destructive dental method for age estimation. *J Forensic Odontostomatol.* 1994;12(I):6-11.
28. Yang H, Golenberg EM, Shoshani J. Proboscidean DNA from museum and fossil specimens: an assessment of ancient DNA extraction and amplification techniques. *Biochemical Genetics.* 1997 Jun;35(5):165-79.
29. Jani G, Johnson A, Parekh U, Thompson T, Pandey A. Effective approaches to three-dimensional digital reconstruction of fragmented human skeletal remains using laser surface scanning [Internet]. *Forensic Science International: Synergy.* Elsevier; 2020 Available from: <https://www.sciencedirect.com/science/article/pii/S2589871X20300486> [Last accessed on 31st January, 2021]
30. Sutton MD, Briggs DE, Siveter DJ. Methodologies for the visualization and reconstruction of three-dimensional fossils from the Silurian Herefordshire Lagerstätte. *Palaeontologia Electronica.* 2001 Jun;4(1):1-7.